

CASO CLÍNICO/CASE REPORT

Superior Cerebellar Artery Dissection in a Patient Diagnosed with Reversible Cerebral Vasoconstriction Syndrome: A Case Report

Dissecção da Artéria Cerebelosa Superior numa Doente Diagnosticada com Síndrome de Vasoconstrição Cerebral Reversível: Um Caso Clínico

ID Tiago Pedro ^{1,*}, Ruben Maia¹, Rafaela Costa^{2,3}, Bárbara Martins^{2,3}, Joana Ribeiro⁴, Rui Domingues⁵, Teresa Brito⁶, Pedro Abreu^{2,3}, Pedro Castro^{2,3,7}, Ricardo Soares-dos-Reis^{2,3,8}

1-Department of Neuroradiology, Centro Hospitalar Universitário de São João, E.P.E., Porto, Portugal

2-Department of Neurology, Centro Hospitalar Universitário de São João, E.P.E., Porto, Portugal

3-Department of Clinical Neurosciences and Mental Health, Faculty of Medicine of University of Porto, Portugal

4-Department of Medicine, Centro Hospitalar do Médio Tejo, E.P.E., Tomar, Portugal

5-Department of Medicine, Hospital de Braga, E.P.E., Braga, Portugal

6-Department of Medicine, Centro Hospitalar Universitário de São João, E.P.E., Porto, Portugal

7-Cardiovascular Research and Development Unit, Faculty of Medicine of University of Porto, Portugal

8-i3s - institute for research and innovation in health, University of Porto, Portugal

DOI: <https://doi.org/10.46531/sinapse/CC/220056/2022>

Abstract

Arterial dissection is an uncommon complication of reversible cerebral vasoconstriction syndrome (RCVS). We describe the case of a 35-year-old woman with a migraine history who presented with recurrent thunderclap headache and focal neurological signs, including right hemiataxia. She had been diagnosed with COVID-19 disease two weeks earlier. Neuroimaging revealed multifocal stenosis of the posterior circulation arteries and dissection of the right superior cerebellar artery. She improved significantly throughout her one-week hospitalization and maintained only mild ataxia. The interplay between COVID-19 disease, RCVS, and arterial dissection requires further investigation.

Resumo

A dissecção arterial é uma complicação rara da síndrome de vasoconstrição cerebral reversível (RCVS). Descrevemos o caso de uma mulher de 35 anos com história de enxaqueca recorrente e sinais neurológicos focais, incluindo hemiataxia direita. Ela tinha sido diagnosticada com a doença COVID-19 duas semanas antes. A neuroimagem revelou estenose multifocal das artérias da circulação posterior e dissecção da artéria cerebelosa superior direita. A doente melhorou significativamente durante a sua hospitalização e manteve apenas ligeira ataxia. A interação entre a doença COVID-19, RCVS, e a dissecção arterial requer mais investigação.

Informações/Informations:

Caso Clínico, publicado em Sinapse, Volume 22, Número 4, outubro-dezembro 2022. Versão eletrônica em www.sinapse.pt;

Case Report, published in Sinapse, Volume 22, Number 4, October-December 2022. Electronic version in www.sinapse.pt

© Autor (es) (ou seu (s) empregador (es)) e Sinapse 2022. Reutilização permitida de acordo com CC BY-NC. Nenhuma reutilização comercial.

© Author(s) (or their employer(s)) and Sinapse 2022. Re-use permitted under CC BY-NC. No commercial re-use.

Keywords:

Cerebral Arterial Diseases/ complications;
Cerebral Arteries;
Cerebrovascular Disorders;
COVID-19;
Vasoconstriction.

Palavras-chave:

Artérias Cerebrais;
COVID-19;
Doenças Arteriais Cerebrais/ complicações;
Perturbações Cerebrovasculares;
Vasoconstrição.

*Autor Correspondente / Corresponding Author:

Tiago Oliveira Pedro
Department of Neuroradiology,
Centro Hospitalar Universitário
de São João, E.P.E.
Al. Prof. Hernâni Monteiro,
4200-319, Porto, Portugal
tiagoliveirapedro@hotmail.com

Recebido / Received: 2022-09-04

Aceite / Accepted: 2022-11-18

Ahead of Print: 2022-12-31

Publicado / Published: 2023-03-09

Introduction

Reversible cerebral vasoconstriction syndrome (RCVS) occurs in the setting of multifocal reversible vasospasm of the intracerebral arteries and manifests with recurrent thunderclap headache, focal neurological signs, seizures, and both ischemic and hemorrhagic strokes. It is commonly triggered by vasoconstrictive drugs or the post-partum state. Vascular abnormalities, such as cervical artery dissection, have been found in 7% to 12% of RCVS patients. To our knowledge, this is the first case reported of RCVS associated with dissection of the superior cerebellar artery (SCA) in a patient who recently recovered from COVID-19.

Case Report

A 35-year-old woman presented to our emergency department with two episodes of bilateral occipital thunderclap headache separated by a three-hour interval, associated with nausea and vomiting, photophobia, and phonophobia. The pain intensity was rated with a 10 out of 10 intensity and did not improve after taking ibuprofen. She did not tolerate orthostatic position, straining, and lifting heavy objects. The patient denied fever, visual disturbances, confusion, trauma, and seizures.

Her past medical conditions included episodic migraine with typical aura, obesity, and lower limb varicose veins. She had had a positive nasopharyngeal swab for SARS-CoV-2 two weeks earlier, but no symptoms were present during the examination. She has been an active smoker since the age of 17 (18 pack-years) but denies alcohol or illicit drug use. Her current medications included sumatriptan *pro re nata* (PRN; 'as needed') and a progestin contraceptive implant, although she had not taken sumatriptan for this headache episode. Family history was irrelevant and vital signs were within normal parameters. Neurological examination revealed lethargy, gaze-evoked nystagmus, horizontal hypermetric saccades, left facial hypoesthesia and mild facial palsy, dysarthria, and right-sided limb ataxia. There was no hemiparesis, and visual fields were normal to confrontation. The patient had normal strength and reflexes of the upper and lower extremities bilaterally. There was no neck stiffness or other signs of meningeal irritation. The patient scored 6 points on the National Institutes of Health Stroke Scale.¹

Initial laboratory studies including blood count, C-reactive protein, cardiac markers, and coagulation studies were unremarkable. Brain computed tomography (CT) was normal at admission but repeat brain CT 8 hours later showed decreased attenuation of the right cerebellar hemisphere which was in accordance with

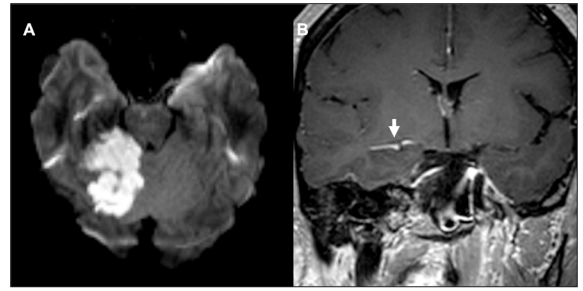

Figure 1. A: Axial diffusion-weighted magnetic resonance imaging (DWI) demonstrating right cerebellar hemisphere restricted diffusion consistent with acute cerebellar ischemia. B: Coronal oblique T1 weighted magnetic resonance vessel wall imaging (VWI) after gadolinium administration showed a long SCA hyperintense filling compatible with arterial dissection and intramural thrombus (white arrow).

the occlusion of the proximal segment of the right SCA found on subsequent CT angiography. Transcranial Doppler (TCD) ultrasound showed increased velocity at the M1 segment of the left middle cerebral artery, A1 portion of the anterior cerebral artery, basilar artery, and both posterior cerebral arteries. Magnetic resonance (MR) angiography disclosed stenosis of the prepontine segment and fusiform dilatation of the ambient and quadrigeminal segments of the right SCA, with an eccentric T1 weighted hyperintensity suggestive of arterial dissection with intramural thrombus (**Fig. 1B**). Luminal irregularities in the V4 segment of both vertebral arteries, basilar artery trunk, anterior inferior cerebellar arteries, left SCA, posterior cerebral arteries, A2 segment of both anterior cerebral arteries, and M2 branches of middle cerebral arteries were also found (**Fig. 2**). Lumbar puncture, further bloodwork, including autoimmun-

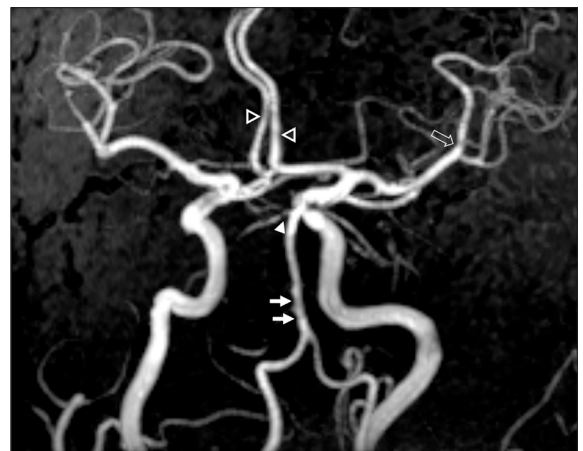

Figure 2. Maximum intensity projection (MIP) of magnetic resonance (MR) angiography showing stenosis of the prepontine segment of the right superior cerebellar artery (white arrowhead) followed by fusiform dilatation of the arterial lumen. Note the discrete multifocal luminal irregularities affecting the basilar artery (white arrows), the M1 segment of the left middle cerebral artery (empty arrow), and the A2 portion of both anterior cerebral arteries (empty arrowheads).

ity serum markers, and transthoracic echocardiogram, were unremarkable.

The diagnosis of RCVS was established (RCVS2 score of 7), and the patient was placed on nimodipine 30 mg three times daily orally, which was titrated to half of the dosage on day 7 of treatment given the improvements in cerebral blood flow velocities after repeating TCD. The patient received antiplatelet therapy during the hospital stay and was discharged to a rehabilitation facility with only mild right-sided ataxia and dysarthria.

Discussion

This case report describes a rare site for arterial dissection in a patient with the classic presentation of RCVS that had been previously diagnosed with SARS-CoV-2 infection. Thunderclap headache in RCVS mimic those of an aneurysmal subarachnoid hemorrhage. They are triggered by exertion or the Valsalva maneuver and recur in approximately 90% of the patients.¹ However, these headaches are different from previous migraine episodes. The mechanisms behind RCVS are not fully understood, but sympathetic-mediated changes in the vascular tone of the distal brain vasculature are generally accepted. Pregnancy, use of vasoconstrictive drugs, invasive neurosurgical procedures, unruptured saccular aneurysms, and cerebral venous thrombosis are commonly associated triggers.² MR angiography is the first-line non-invasive investigation and TCD may help predict ischemic complications.³ RCVS may be complicated by subarachnoid hemorrhage, stroke, and arterial dissection. While the presentation of our patient may be typical, the dissection of the SCA associated with RCVS is an unusual finding. A series of 20 cases of RCVS associated with cervical artery dissection found that recurrent thunderclap headache was the most common presentation. The demographics of these patients matched those of RCVS and cervical artery dissection alone, although there was an unusually high frequency of multiple vertebral artery dissection. The lack of autonomic control of the posterior circulation in outcoming rapid changes in the blood pressure compared to the anterior circulation may explain why these arteries were predominantly involved when the dissection was multifocal.⁴ At 3 months, patients were discharged with a modified Rankin Scale (mRS) score of 0 and vasoconstriction had resolved in all patients. However, 9 out of 30 dissected arteries developed either residual stenosis or aneurysms.⁵

Superior cerebellar artery dissection is already a rare entity on its own with only a few cases previously described. Contrary to the SCA, the posterior inferior

cerebellar artery (PICA) seems to be the most dissected cerebellar artery. Cerebellar artery dissection is more common on the proximal arterial segment and shows a young female predominance. Cerebellar ischemia is found in almost half of the patients and headache is the most common presenting symptom.⁶ Whether RCVS or SCA dissection started first in this patient remains elusive. RCVS may raise the likelihood of arterial dissection by increasing intraluminal pressure after the stenosis, but the intima dissection can also release vasoactive substances capable of inducing vasospasm.⁵ The low incidence of both SCA dissection and RCVS makes a causal relation more likely.

Vasoactive substance use is a known trigger factor for RCVS, but not for arterial dissection. However, inflammation is a known risk factor for both. Cases of common, internal carotid and vertebral arteries dissection in asymptomatic COVID-19 patients have been reported,⁷⁻¹⁰ but no record of cerebellar arteries involvement is described to date. The viral infection is set to trigger an inflammatory response with consequent endothelial damage and intimal vessel disruption.¹¹ These patients exhibited elevated leukocyte counts and inflammatory markers, so the lack of these findings and the timing of our patients' spontaneous dissection raises questions on whether the SARS-CoV-2 infection may have played a part in her presentation. The role of COVID-19 disease on RCVS is also not straightforward. RCVS has been found in two patients with COVID-19 disease,^{12,13} but this phenomenon was not attributed directly to the infection itself. SARS-CoV-2 enters cells via the ACE2-receptors and the downregulation of those proteins may lead to increased brain vessel hypertonia and promote cerebral vasospasm.¹⁴

Our study was limited due to the lack of follow-up imaging, but it was deemed unnecessary given the favorable clinical improvement. However, the interplay between SARS-CoV-2 infection, RCVS, and arterial dissection requires further investigation. ■

Data availability statement

The data that support the findings of this study are available from the corresponding author, TP, upon reasonable request.

Acknowledgements/Agradecimientos:

The authors would like to thank the patient and her family for cooperating with data acquisition and consenting to this publication.

Contributorship Statement / Declaração de Contribuição

TP, RM, RC, BM, RSR: Design, writing, and final approval.
JR, RD, TB, PA, PC: Critical review with intellectual input and final approval.

Responsabilidades Éticas

Conflitos de Interesse: O Dr. Ricardo Soares-dos-Reis recebeu apoio não financeiro da Bayer para participação em reuniões; Biogen; Boehringer Ingelheim; Daiichi Sankyo; Eisai; GE Healthcare; Mylan; Novartis; Roche; Sanofi; Teva. O Dr. Ricardo Soares-dos-Reis recebeu honorários de palestrante/consultoria da Roche e da Biogen. O Dr. Ricardo Soares-dos-Reis recebeu uma bolsa de investigação da Biogen. Os restantes autores não têm conflitos de interesse relevantes ou subvenções a declarar.

Fontes de Financiamento: Não existiram fontes externas de financiamento para a realização deste artigo.

Confidencialidade dos Dados: Os autores declaram ter seguido os protocolos da sua instituição acerca da publicação dos dados de doentes.

Consentimento: Consentimento do doente para publicação obtido.

Proveniência e Revisão por Pares: Não comissionado; revisão externa por pares.

Ethical Disclosures

Conflicts of Interest: Dr. Ricardo Soares-dos-Reis has received non-financial support for meeting attendance from Bayer; Biogen; Boehringer Ingelheim; Daiichi Sankyo; Eisai; GE Healthcare; Mylan; Novartis; Roche; Sanofi; Teva. Dr. Ricardo Soares-dos-Reis has received speaker/consulting fees from Roche and Biogen. Dr. Ricardo Soares-dos-Reis has received a research grant from Biogen. The remaining authors have no relevant conflicts of interest or grant support to declare.

Financing Support: This work has not received any contribution, grant or scholarship.

Confidentiality of Data: The authors declare that they have followed the protocols of their work center on the publication of data from patients.

Patient Consent: Consent for publication was obtained.

Provenance and Peer Review: Not commissioned; externally peer reviewed.

References / Referências

1. Singhal AB, Hajj-Ali RA, Topcuoglu MA, Fok J, Bena J, Yang D, et al. Reversible cerebral vasoconstriction syndromes: analysis of 139 cases. *Arch Neurol*. 2011;68:1005-12. doi: 10.1001/archneurol.2011.68.
2. Singhal AB. Posterior Reversible Encephalopathy Syndrome and Reversible Cerebral Vasoconstriction Syndrome as Syndromes of Cerebrovascular Dysregulation. *Continuum (Minneapolis)*. 2021;27:1301-20. doi: 10.1212/CON.0000000000001037.
3. Chen SP, Fuh JL, Chang FC, Lin JF, Shia BC, Wang SJ. Transcranial color doppler study for reversible cerebral vasoconstriction syndromes. *Ann Neurol*. 2008;63:751-7. doi: 10.1002/ana.21384.
4. Fugate JE, Rabinstein AA. Posterior reversible encephalopathy syndrome: clinical and radiological manifestations, pathophysiology, and outstanding questions. *Lancet Neurol*. 2015;14:914-925. doi: 10.1016/S1474-4422(15)00111-8.
5. Mawet J, Boukobza M, Franc J, Sarov M, Arnold M, Bousser MG, et al. Reversible cerebral vasoconstriction syndrome and cervical artery dissection in 20 patients. *Neurology*. 2013;81:821-4. doi: 10.1212/WNL.0b013e3182a2cbe2.
6. Gotoh H, Takahashi T, Shimizu H, Ezura M, Tominaga T. Dissection of the superior cerebellar artery: a report of two cases and review of the literature. *J Clin Neurosci*. 2004;11:196-9. doi: 10.1016/s0967-5868(03)00136-x.
7. Gencler OS, Ege MR, Aslan A. Unilateral common carotid artery dissection in a patient with recent COVID-19: An association or a coincidence? *J Clin Neurosci*. 2021;87:26-28. doi: 10.1016/j.jocn.2021.02.010.
8. Patel P, Khandelwal P, Gupta G, Singla A. COVID-19 and cervical artery dissection- A causative association? *J Stroke Cerebrovasc Dis*. 2020;29:105047. doi: 10.1016/j.jstrokecerebrovasdis.2020.105047.
9. Purdy K, Long R, Jickling G. Case Report: COVID-19 Infection and Cervical Artery Dissection. *Am J Trop Med Hyg*. 2022;106:874-6. doi: 10.4269/ajtmh.21-0999.
10. Chang J, Le P. A case of carotid artery dissection in a patient with post-covid-19 syndrome. *Chest*. 2021;160:A860. doi: 10.1016/j.chest.2021.07.806. [11] DeBette S, Leys D. Cervical-artery dissections: predisposing factors, diagnosis, and outcome. *Lancet Neurol*. 2009;8:668-78. doi: 10.1016/S1474-4422(09)70084-5.
12. Dakay K, Kaur G, Gulko E, Santarelli J, Bowers C, Mayer SA, et al. Reversible cerebral vasoconstriction syndrome and dissection in the setting of COVID-19 infection. *J Stroke Cerebrovasc Dis*. 2020;29:105011. doi: 10.1016/j.jstrokecerebrovasdis.2020.105011.
13. Mansoor T, Alsarah AA, Mousavi H, Khader Elias J, Girotra T, Hussein O. COVID-19 Associated Reversible Cerebral Vasoconstriction Syndrome Successfully Treated with Nimodipine and Aspirin. *J Stroke Cerebrovasc Dis*. 2021;30:105822. doi: 10.1016/j.jstrokecerebrovasdis.2021.105822.
14. Vieira C, Nery L, Martins L, Jabour L, Dias R, Simões E Silva AC. Downregulation of Membrane-bound Angiotensin Converting Enzyme 2 (ACE2) Receptor has a Pivotal Role in COVID-19 Immunopathology. *Curr Drug Targets*. 2021;22:254-81. doi: 10.2174/1389450121666201020154033.